

# Nimotuzumab with Concomitant Chemoradiation as an Organ Preservation Treatment in Advanced Muscle Invasive Bladder Cancer

Shyam Ji Rawat<sup>1</sup>, Rajesh Jain<sup>2</sup>, Ramez Ahmed<sup>3</sup>

## How to cite this article:

Shyam Ji Rawat, Rajesh Jain, Ramez Ahmed/Nimotuzumab with Concomitant Chemoradiation as an Organ Preservation Treatment in Advanced Muscle Invasive Bladder Cancer/Indian J Canc Educ Res 2022;10(1):9-14.

## Abstract

**Introduction:** Radical Cystectomy (RC) and lymph node dissection is standard of care in MIBC. Bladder preservation techniques like trimodal therapy (TMT) has shown similar outcomes to RC with a complete response (CR) rate of 64-74%, 5 year overall survival (OS) rate of 50-70% along with 40-60% of bladder preservation. As bladder cancers show EGFR overexpression, anti-EGFR can be a potential treatment option in improving outcomes.

**Method:** We retrospectively evaluated Nimotuzumab with concomitant chemoradiation (CRT) in Muscle invasive advanced bladder cancer (MIBC). Effectiveness and safety outcomes were analysed in these patients.

**Results:** Sixteen patients with a transitional cell carcinoma and mean age of 63.8 ( $\pm 4.4$ ) were included Majority of the patients were male (87.5%) and 87.5% patients had tobacco addictions. All patients had an Objective Response Rate (ORR) (15 complete response and 1 partial response). With a median follow up duration of 61 months, median OS and Disease Free Survival (DFS) was not reached. DFS & OS rate of 1, 3, 5 and 7 year was 100% & 100%, 93.8% & 93.8%, 81.3% & 93.8% and 81.3% & 87.5%, respectively. Two patients had metastasis and one patient had recurrence. Two deaths were reported. Only two RC were performed subjecting an organ preservation rate of 87.5%. There were no grade 3/4 AEs recorded.

**Conclusion:** Nimotuzumab with concomitant CRT improves outcomes with manageable toxicity and can play a potential role as bladder preservation treatment option.

**Keywords:** Anti-EGFR; Bladder Cancer; Chemoradiation; MIBC; Nimotuzumab; Organ Preservation.

## Introduction

India is ranked sixth for incidence of bladder cancer globally. With an age standardized rate (ASR) of 1.6, incidence of bladder cancer constitutes to around 2% (21,096) of all cancers. It has a 5 year prevalence

of 49,257, with 11,154 patients dying each year. It is found to be 3.73 times more common in men than in women. It is estimated that there will be a 71.2% increase in the new number of cases each year by 2040.<sup>1</sup> Mean age at presentation of the disease is around 59-60 years with Transitional cell carcinoma (TCC) being the most common histological type.<sup>2,3</sup>

With 5 year survival rate >88%, majority of the patients (70%) account for non muscle invasive bladder cancer (NMIBC). In remaining 30% patients the tumor invade past the bladder submucosa/mucosa and are known as muscle invasive bladder cancer (MIBC). In addition to which 10-20% of NMIBC eventually progress to MIBC. Such cases are associated with higher risk of metastasis and

**Author Affiliation:** <sup>1</sup>Professor, <sup>2</sup>Associate Professor, <sup>1,2</sup>Department of Radiation Oncology, <sup>3</sup>Clinical Research, <sup>3</sup>Department of Stetics, NSCB Medical College & Government Cancer Hospital, Jabalpur 482003, Madhya Pradesh, India.

**Corresponding Author: Rajesh Jain**, Associate Professor, Department of Radiation Oncology, NSCB Medical College & Government Cancer Hospital, Jabalpur 482003, Madhya Pradesh, India.

**E-mail:** [drrajeshonco@gmail.com](mailto:drrajeshonco@gmail.com)

**Received on:** 26-10-2021

**Accepted on:** 19.11.2021

death.<sup>4,5</sup> Radical Cystectomy (RC) and lymph node dissection is standard of care in MIBC. Neoadjuvant cisplatin based chemotherapy is also recommended for eligible patients. Bladder preservation alternatives are employed in patients where cystectomy is not contemplated either for clinical or personal reasons. Concurrent chemoradiation (CRT) is the mainstay in these patients.<sup>6</sup>

Epidermal growth factor receptor (EGFR) is considered as a marker of poor prognosis and has been shown to have abnormal expression in many cancers.<sup>7</sup> EGFR overexpression is seen in up to 74% of bladder cancer tissue specimens and is more common and occurs more frequently in MIBC than in NMIBC.<sup>8,9</sup> Prior research has shown that EGFR overexpression has been associated with bladder progression and poor clinical outcomes.<sup>10,11</sup>

Nimotuzumab is an anti EGFR humanized monoclonal antibody. In India, it is approved in head and neck cancer and has shown to improve outcomes in concurrent with chemoradiation in locally advanced cases.<sup>12</sup> In this study, we have retrospectively evaluated the potential use of Nimotuzumab with concomitant CRT in MIBC in improving clinical outcomes and as a bladder preservation treatment option.

## Materials Andmethods

Data was extracted from hospital records retrospectively from 2014-2017 at a government hospital in Jabalpur. Analysis was performed in May 2021, patients continue on follow up till date. Information on tumor and patient characteristics, treatment, response and follow up were collected and analysed. Tumor was staged using American Joint Commission on Cancer (AJCC) 8th Edition. Patients with histologically confirmed MIBC;  $\geq 18$  years of age; treated with Nimotuzumab (200mg;  $\geq 6$  cycles) with concomitant CRT were included in this analysis. Patients having recurrent or metastatic disease; prior cystectomy; treated with prior anti-EGFR therapy were excluded.

## Parameters evaluated

Tumor response was evaluated 4 weeks post treatment based on response criteria in solid tumors (Recist 1.1). Disease free survival (DFS) was defined as time from start of treatment till disease recurrence or metastasis. Overall Survival (OS) was defined as time from start of treatment till death. Adverse events (AE) were evaluated based on

Common Terminology Criteria for Adverse Events (CTCAE) 4.0. Attempts were made to follow up with patients for survival data. Patients who were lost to follow up were censored.

## Statistical Analysis

Basic statistics was applied for the analysis. Kaplan Meir plots for DFS and OS were drawn using SAS 9.4.

## Results

### Patient Characteristics

A total of 16 patients were included with a mean age of 63.8 ( $\pm 4.4$ ). All patients had transitional cell advanced MIBC. Majority of the patients were male (87.5%), tumor size T  $\geq 3$  (81.4%) and 87.5% patients had different forms of tobacco addictions. Table 1 shows the patient and tumor characteristics.

**Table 1:** Patient and Tumor Characteristics.

<b>Age</b>		
Mean ( $\pm$ SD)	63.8 ( $\pm$ 4.4)	
<b>Gender</b>		
Male	14	87.5%
Female	2	12.5%
<b>Addictions</b>		
Tobacco	6	37.5%
Smoking	6	37.5%
Nash Manjan	1	6.3%
Gutka	1	6.3%
Alcohol	1	6.3%
None	1	6.3%
<b>Comorbidities</b>		
Diabetes	4	25.0%
Hypertension	5	31.3%
Diabetes and Hypertension	2	12.5%
Hypothyroid	1	6.3%
Stroke	1	6.3%
Breast Cancer	1	6.3%
No Comorbidity	6	37.5%
<b>Tumor Stage</b>		
Stage II	3	18.8%
Stage IIIA	12	75.0%
Stage IIIB	1	6.3%
<b>TNM Stage</b>		
T2N0	3	18.8%
T3N0	8	50.0%

T3N1	3	18.8%
T3N2	1	6.3%
T4N0	1	6.3%
<b>Histopathological Grade</b>		
Grade II	4	25%
Grade III	12	75%
<b>Number of Lesions</b>		
Single	13	81.3%
Multiple (> 1)	3	18.8%

**Treatment**

All patients were treated with Nimotuzumab 200 mg in concomitant with cisplatin (40 mg/m<sup>2</sup> weekly) and 3-dimensional conformal radiation therapy (3D-CRT) of 60 Gy (2Gy/day for 5 days a week, with a total of 30 sessions) (50 Gy to bladder and nodal region and 10 Gy as boost for bladder). Average number of Nimotuzumab cycles was 6.9 (±0.33). Four patients who had nodal involvement were given 2 cycles of Gemcitabine (1250 mg/m<sup>2</sup>) and Carboplatin (AUC 5) as induction chemotherapy (ICT).

**Response Rate**

All patients (100%) had an objective response rate (ORR), of which 15(93.8%) patients had complete response (CR) and one patient (6.3%) showed partial response (PR) after treatment with Nimotuzumab with concomitant CRT.

**Disease Free Survival (DFS) and Overall Survival (OS)**

The median follow up duration was 61 (Range: 23-84) months. Median DFS and OS was not reached (Figure 1 and 2).

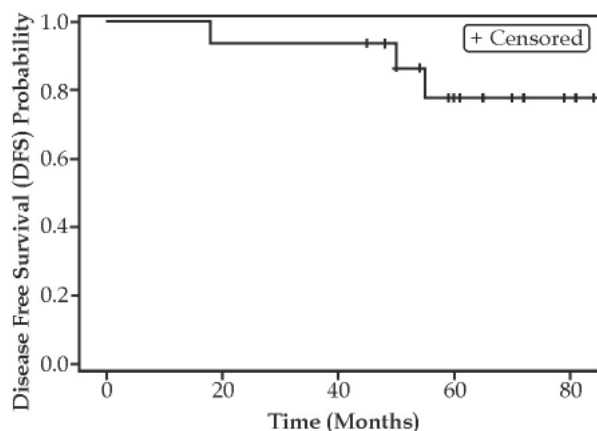

Fig. 1: Disease Free Survival (DFS) Kaplan Meir Plot

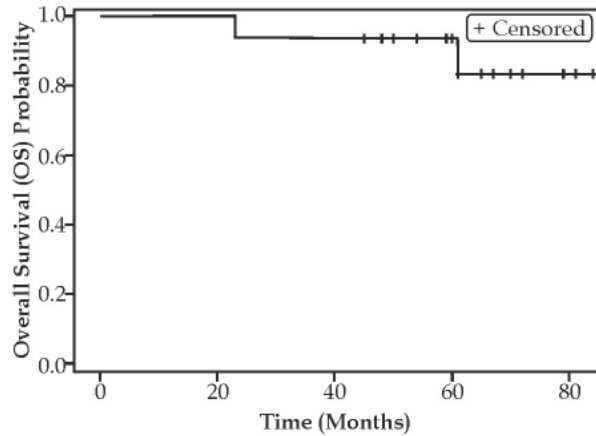

Fig. 2: Overall Survival (OS) Kaplan Meir Plot.

DFS rate of 1, 3, 5 and 7 year was found to be 100%, 93.8%, 81.3% and 81.3%, respectively. OS rate of 1, 3, 5 and 7 year was found to be 100%, 93.8%, 93.8% and 87.5%, respectively.

**Safety**

A total of 29 AEs were recorded (93.1 % Grade 1 and 6.9% Grade 2) (Table 2). There were No Grade 3 and Grade 4 AE recorded.

Table 2: Adverse Events (AEs).

Adverse Event (AE)	Grade 1	Grade 2
Neutropenia	4	0
Mucositis	2	0
Vomiting	7	0
Loose Motion	9	2
Skin Reactions	5	0
<b>Total</b>	<b>27</b>	<b>2</b>

**Discussion**

RC with or without neoadjuvant chemotherapy has been the mainstay in treatment of MIBC. However, morbidity and mortality with this option remain a concern.<sup>13</sup> It can also have a significant impact on quality of life (QoL) with urinary diversions leading to an altered body image, and genitourinary or sexual dysfunction.<sup>14,15</sup>

Recently, organ preservation strategies are being employed to delay if not prevent RC. CRT following transurethral resection of the bladder tumor (TURBT), named trimodal therapy (TMT) has shown similar outcomes with better QoL.<sup>15,16</sup> TMT has demonstrated a CR rate of 64-74%, 5 year overall survival rate of 50-70% along with 40-60% of bladder preservation. Patient selection is crucial for employing bladder preservation treatment as CRT non responders show lower survival

compared to compared to CRT responders. Patients with large tumor size (>5 cm), locally advanced stage ( $\geq$  T3), multifocal disease, and the presence of hydronephrosis are shown to have unfavorable CRT response.<sup>17</sup>

EGFR signalling has been shown to regulate the cell proliferation, apoptosis, angiogenesis, invasion, and tumor metastasis observed in preclinical models of transitional cell carcinoma of the bladder.<sup>18</sup> About two thirds of advanced MIBC display EGFR overexpression and is correlated with primary tumor stage, recurrence, progression and patient survival.<sup>19</sup> Several anti EGFR tyrosine kinase inhibitors (TKIs) and monoclonal antibodies (MAbs) have been evaluated as potential treatment option.

Geftinib, in a phase 2 study was combined with gemcitabine and cisplatin in the treatment of advanced urothelial carcinoma. The outcomes of the study showed an ORR of 42.6%, median OS of 15.1 months and median time to progression of 7.4 months. Addition of gefitinib did not seem to improve outcomes compared to only chemotherapy.<sup>20</sup> A phase 2 study evaluated erlotinib as neoadjuvant therapy before RC in MIBC. At surgery, it was found that 25% patients had pT0 and 35% were down staged to pT1 or less. Half of the patient population (50%) were alive at a median follow up duration of 24.8 months.<sup>21</sup> The dual EGFR and HER2 inhibitor, lapatinib, has mostly been evaluated as a second line or maintenance therapy in metastatic disease.<sup>22-24</sup> EORTC 30061, phase 1 trail, evaluated maximum tolerated dose of lapatinib with gemcitabine and cisplatin in advanced urothelial carcinoma. With an ORR of 59%, 1,250mg of lapatinib was determined as the maximally tolerated dose with this combination.<sup>25</sup> Cetuximab combined with paclitaxel in previously treated metastatic urothelial cancer showed an ORR of 25%, median PFS of 16.4 weeks and median OS of 42 weeks.<sup>26</sup> A phase 1/2, single arm, study evaluated cetuximab with 5FU and Mitomycin C or cisplatin with concurrent radiotherapy in MIBC. Three month pathological CR rate of 88%, five local progressions and four deaths were reported. Local control at 3 months was 77%; 12 month muscle invasive loco regional progression free survival (LPFS) was 93%, metastatic free survival of 90% and OS of 87%. Twelve patients (43%) reported at least one significant AE, grade 4 toxicities observed were dyspnea, atrial fibrillation, interstitial pneumonitis, sepsis, thromboembolism, neutropenia and palpitations. The most common grade 3 AE were skin rash, diarrhoea, low platelet count, low white blood cell count, fever and haematuria.<sup>27,28</sup>

Panitumumab with concurrent RT after induction chemotherapy and lymph node dissection in MIBC was evaluated by Fransen van de Putte EE et al.<sup>29</sup> CR was achieved in 29 of 31 patients (94%) and at a median follow up of 34 months, 4 patients had recurrence and 3 (10%) underwent RC. However, 16% patients experienced grade 3/4 AE and four patients discontinued treatment due to toxicity. While more research is warranted, anti-EGFR treatment has a potential role as bladder preservation technique in MIBC.

In this study, we retrospectively evaluated Nimotuzumab with concomitant CRT in MIBC in terms of effectiveness and safety. Similar to historical studies, patients in this study were of old age (mean=63.8), having tobacco addictions (87.5%) and majority were male (87.5%). Most of the patients (81.4%) had tumor size T  $\geq$ 3. Four patients had nodal disease where 2 cycles of prior ICT was given. All patients (100%) had ORR (15 CR and 1 PR). With a median follow up duration of 61 months, DFS & OS rate of 1, 3, 5 and 7 year was 100% & 100%, 93.8% & 93.8%, 81.3% & 93.8% and 81.3% & 87.5%, respectively. Higher-grade bladder malignancies have tendency of local or distant invasion most commonly in lymph nodes, lungs, bone or liver. In our study, two patients had lung metastasis at 18 and 55 month, both of them had multiple lesions, grade III, large tumor size (T3) and the latter had nodal disease (N2). These two patients died at 23 and 61 months, respectively. Employing ICT in such patients followed by Nimotuzumab with CRT can potentially prevent or delay metastasis and disease spread, thereby improving survival time as seen in the second patient. Only two patients (12.5%) underwent RC, which shows that this treatment can be a potential bladder preservation treatment option with an organ preservation rate of 87.5%. One patient who had T3N1 tumor attained a PR and hence RC was performed. The patient showed good response after surgery and was disease free and alive till 48 months of follow-up. The second patient also had a T3N1 tumor, with primary recurrence at 50th month underwent RC. The patient showed good response after surgery and was disease free and alive till 67 months of follow-up. Even though it was observed that patients with high tumor size and nodal involvement subsequently required a RC, Nimotuzumab with CRT does seem to play a role in improving long term survival. There were no grade 3/4 AEs recorded. A total of 29 AEs (93.1% Grade 1 and 6.9% Grade 2) were recorded which were manageable.

To the best of our knowledge, this is the first

report on use of Nimotuzumab with concomitant CRT in advanced MIBC. Apart from its retrospective nature, limitations of this study include small sample size, single centered and single arm study. Further research in terms of controlled trials is warranted to verify these results and to analyze patient selection criteria for anti-EGFR treatment.

## Conclusion

Nimotuzumab with concomitant CRT improves outcomes with manageable toxicity and can play a potential role as bladder preservation treatment option.

## References

- World Health Organization International Agency for Research on Cancer (IARC). Global Cancer Observatory (GCO) (2020) [Accessed 30 June 2021] Available from: <https://gco.iarc.fr/>
- Prakash G, Pal M, Odaiyappan K, Shinde R, Mishra J, Jalde D, et al. Bladder cancer demographics and outcome data from 2013 at a tertiary cancer hospital in India. *Indian J Cancer*. 2019;56:54-8
- Gupta P, Jain M, Kapoor R, Muruganandham K, Srivastava A, Mandhani A. Impact of age and gender on the clinicopathological characteristics of bladder cancer. *Indian J Urol*. 2009; 25: 207-10.
- Rayn KN, Hale GR, Grave GP, Agarwal PK. New therapies in nonmuscle invasive bladder cancer treatment. *Indian J Urol*. 2018; 34: 11-9.
- Pinto IG. Systemic therapy in bladder cancer. *Indian J Urol*. 2017; 33: 118-26.
- González Del Alba A, De Velasco G, Lainez N, Maroto P, Morales-Barrera R, Muñoz-Langa J, et al. SEOM clinical guideline for treatment of muscle-invasive and metastatic urothelial bladder cancer (2018). *Clin Transl Oncol*. 2019; 21(1): 64-74.
- Neal DE, Sharples L, Smith K, Fennelly J, Hall RR, Harris AL. The epidermal growth factor receptor and the prognosis of bladder cancer. *Cancer*. 1990; 65(7): 1619-25.
- Chaux A, Cohen JS, Schultz L, Albadine R, Jadallah S, Murphy KM, et al. High epidermal growth factor receptor immunohistochemical expression in urothelial carcinoma of the bladder is not associated with EGFR mutations in exons 19 and 21: a study using formalin-fixed, paraffin-embedded archival tissues. *Hum Pathol*. 2012; 43(10): 1590-5.
- Mooso BA, Vinall RL, Mudryj M, Yap SA, de Vere White RW, Ghosh PM. The role of EGFR family inhibitors in muscle invasive bladder cancer: a review of clinical data and molecular evidence. *J Urol*. 2015; 193(1): 19-29.
- Abbosh PH, McConkey DJ, Plimack ER. Targeting Signaling Transduction Pathways in Bladder Cancer. *Curr Oncol Rep*. 2015; 17(12): 58.
- van Kessel KE, Zuiverloon TC, Alberts AR, Boormans JL, Zwarthoff EC. Targeted therapies in bladder cancer: an overview of in vivo research. *Nat Rev Urol*. 2015; 12(12): 681-94.
- Patil VM, Noronha V, Joshi A, Agarwal J, Ghosh-Laskar S, Budrukkar A, et al. A randomized phase 3 trial comparing Nimotuzumab plus cisplatin chemoradiotherapy versus cisplatin chemoradiotherapy alone in locally advanced head and neck cancer. *Cancer*. 2019; 125(18): 3184-97.
- Rosario DJ, Becker M, Anderson JB. The changing pattern of mortality and morbidity from radical cystectomy. *BJU Int*. 2000; 85(4): 427-30.
- Caffo O, Fellin G, Graffer U, Luciani L. Assessment of quality of life after cystectomy or conservative therapy for patients with infiltrating bladder carcinoma. A survey by a self-administered questionnaire. *Cancer*. 1996; 78(5): 1089-97.
- Kimura T, Ishikawa H, Kojima T, Kandori S, Kawahara T, Sekino Y, et al. Bladder preservation therapy for muscle invasive bladder cancer: the past, present and future. *Jpn J Clin Oncol*. 2020; 50(10): 1097-107.
- Arcangeli G, Strigari L, Arcangeli S. Radical cystectomy versus organ-sparing trimodality treatment in muscle-invasive bladder cancer: A systematic review of clinical trials. *Crit Rev Oncol Hematol*. 2015; 95(3): 387-96.
- Tanaka H, Kijima T, Fujii Y. Bladder preservation therapy in muscle-invasive bladder cancer: Current evidence and future perspectives. *AME Med J*. 2020; 5: 16.
- Bellmunt J, Hussain M, Dinney CP. Novel approaches with targeted therapies in bladder cancer. Therapy of bladder cancer by blockade of the epidermal growth factor receptor family. *Crit Rev Oncol Hematol*. 2003; 46(suppl): S85-S104.
- Lipponen P, Eskelinen M. Expression of epidermal growth factor receptor in bladder cancer as related to established prognostic factors, oncoprotein (c-erbB-2, p53) expression and long-term prognosis. *Br J Cancer*. 1994; 69: 1120-5.
- Philips GK, Halabi S, Sanford BL, Bajorin D, Small EJ. A phase II trial of cisplatin (C), gemcitabine (G) and gefitinib for advanced urothelial tract carcinoma: results of Cancer and Leukemia Group B (CALGB) 90102. *Ann Oncol*. 2009; 20(6): 1074-9.
- Pruthi RS, Nielsen M, Heathcote S, Wallen EM, Rathmell WK, Godley P, et al. A phase II trial of neoadjuvant erlotinib in patients with muscle-invasive bladder cancer undergoing radical cystectomy: clinical and pathological results. *BJU Int*. 2010; 106(3): 349-54.

22. Wülfing C, Machiels JP, Richel DJ, Grimm MO, Treiber U, De Groot MR, et al. A single-arm, multicenter, open-label phase 2 study of lapatinib as the second-line treatment of patients with locally advanced or metastatic transitional cell carcinoma. *Cancer*. 2009; 115: 2881-90.
23. Tang S, Dorff TB, Tsao-Wei D, Massopust K, Ketchens C, Goldkorn JH, et al. Single arm phase II study of docetaxel and lapatinib in metastatic urothelial cancer: USC trial 4B-10-4. *J Clin Oncol*. 2016; 34(2): 424.
24. Powles T, Huddart RA, Elliott T, Sarker SJ, Ackerman C, Jones R, et al. Phase III, Double-Blind, Randomized Trial That Compared Maintenance Lapatinib Versus Placebo After First-Line Chemotherapy in Patients With Human Epidermal Growth Factor Receptor 1/2-Positive Metastatic Bladder Cancer. *J Clin Oncol*. 2017; 35: 48-55.
25. Cerbone L, Sternberg CN, Sengeløv L, Agerbaek M, Van Herpen C, Marreaud S, et al. Results from a Phase I Study of Lapatinib with Gemcitabine and Cisplatin in Advanced or Metastatic Bladder Cancer: EORTC Trial 30061. *Oncology*. 2016; 90: 21-8.
26. Wong YN, Litwin S, Vaughn D, Cohen S, Plimack ER, Lee J, et al. Phase II trial of cetuximab with or without paclitaxel in patients with advanced urothelial tract carcinoma. *J Clin Oncol*. 2012; 30(28): 3545-51.
27. Hussain SA, Buckley L, Kaur B, Hendron C, Zarkar A, Ford D, et al. Phase I/II trial of cetuximab with 5-fluorouracil and mitomycin C concurrent with radiotherapy in patients with muscle invasive bladder cancer. *J Clin Oncol*. 2017; 35(15): 4527.
28. James ND, Pirrie S, Liu W, Ford D, Zarkar A, Southgate E, et al. A phase I/II feasibility study of cetuximab with 5FU and mitomycin C or cisplatin with concurrent radiotherapy in muscle invasive bladder cancer. *J Clin Oncol*. 2020; 38(6): 491.
29. Franssen van de Putte EE, Pos F, Doodeman B, van Rhijn BWG, van der Laan E, Nederlof P, et al. Concurrent Radiotherapy and Panitumumab after Lymph Node Dissection and Induction Chemotherapy for Invasive Bladder Cancer. *J Urol*. 2019; 201(3): 478-85.

